Bones of the Skull

Lateral View



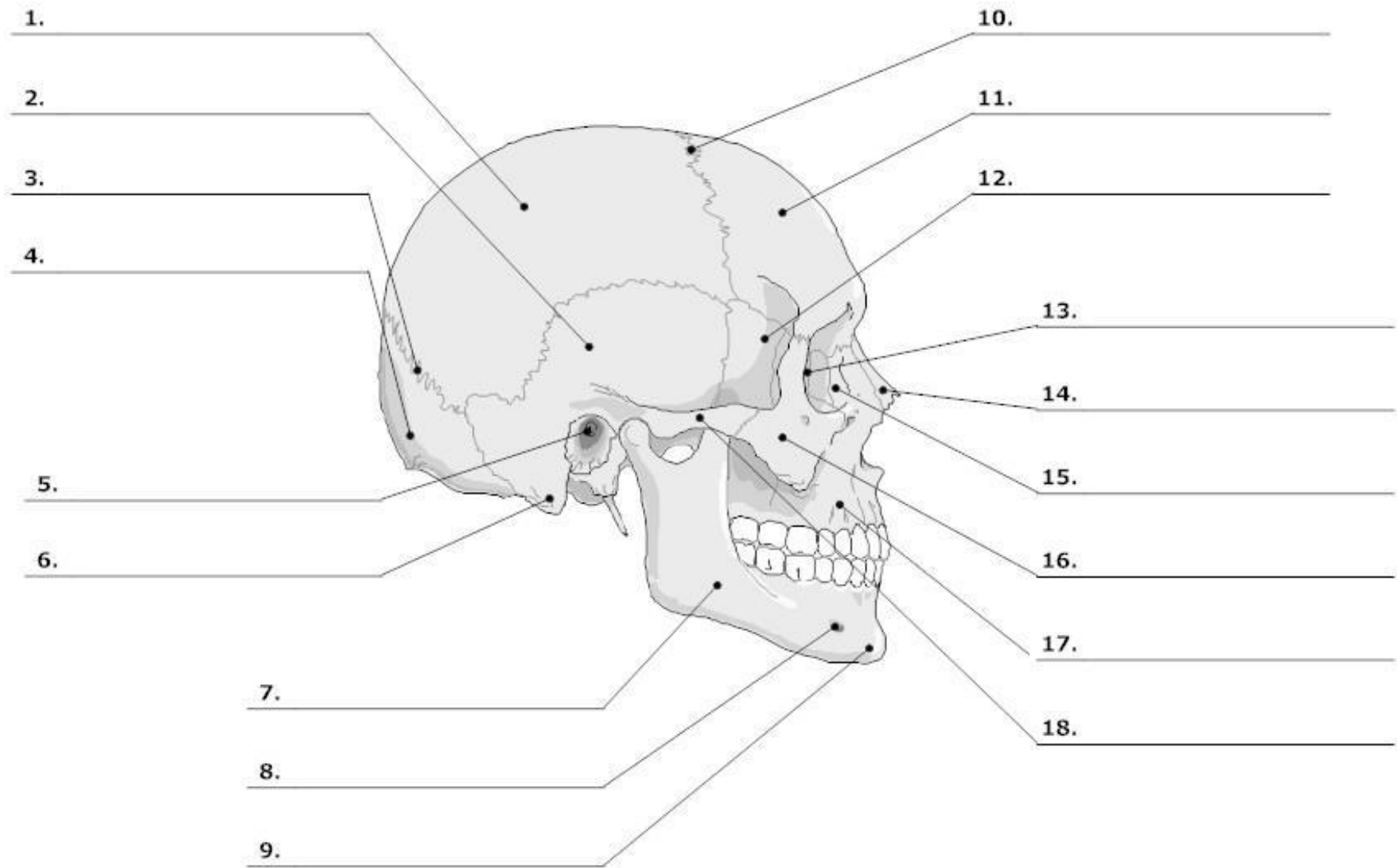

Bones of the Skull

Anterior View



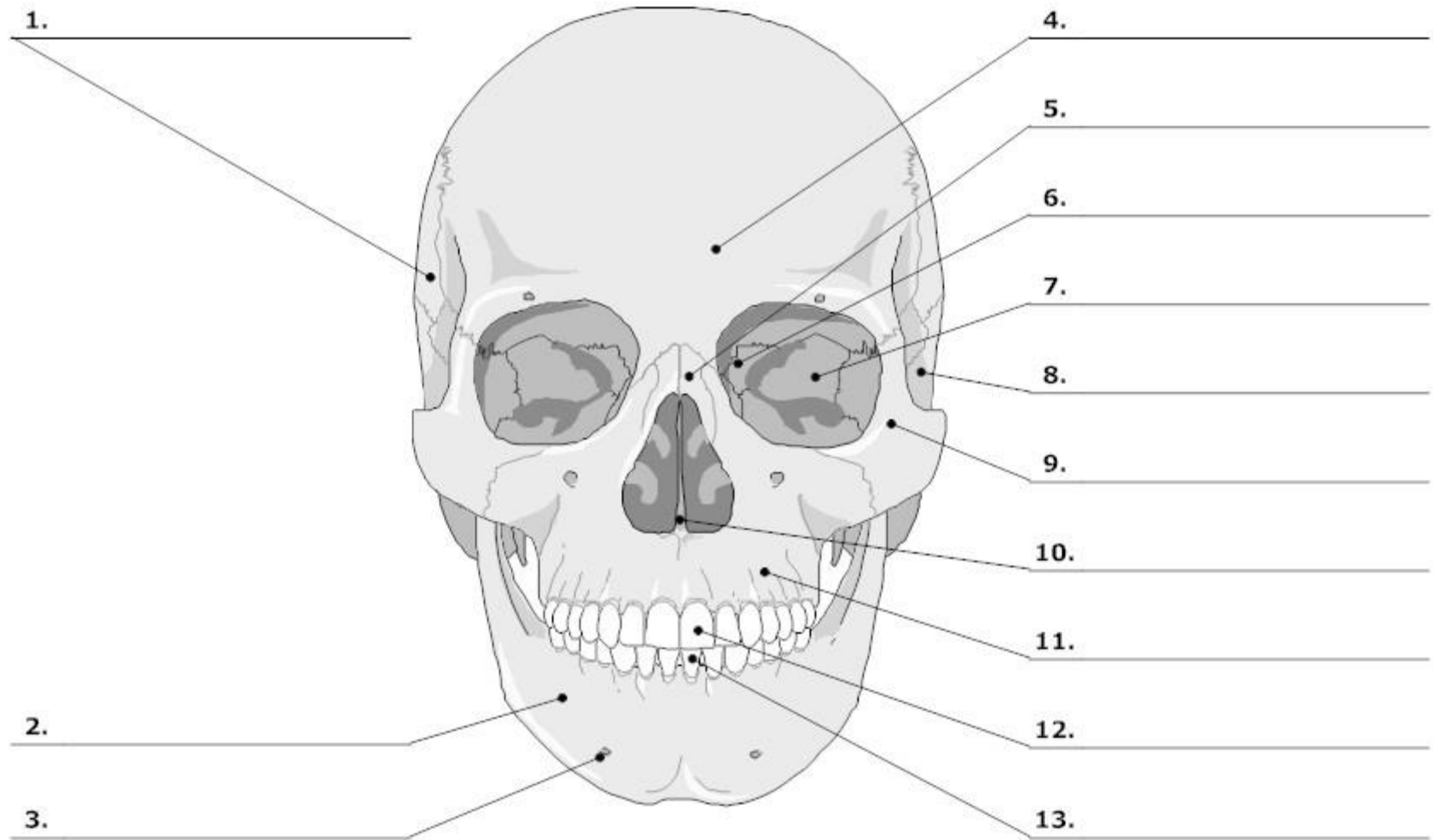

Bones of the Skull

Inferior View



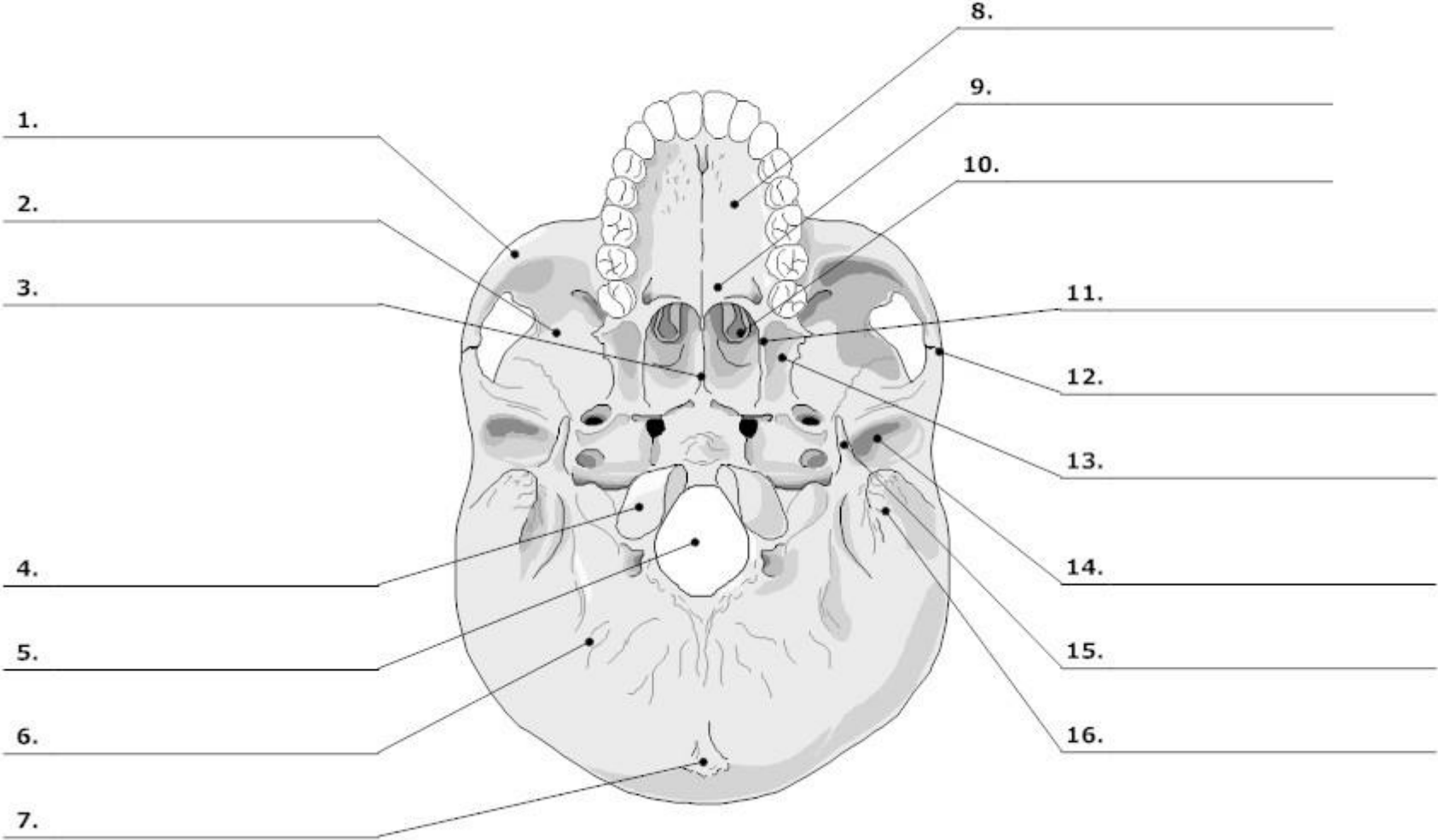

Vertebral Column

